Supplementary Material

A



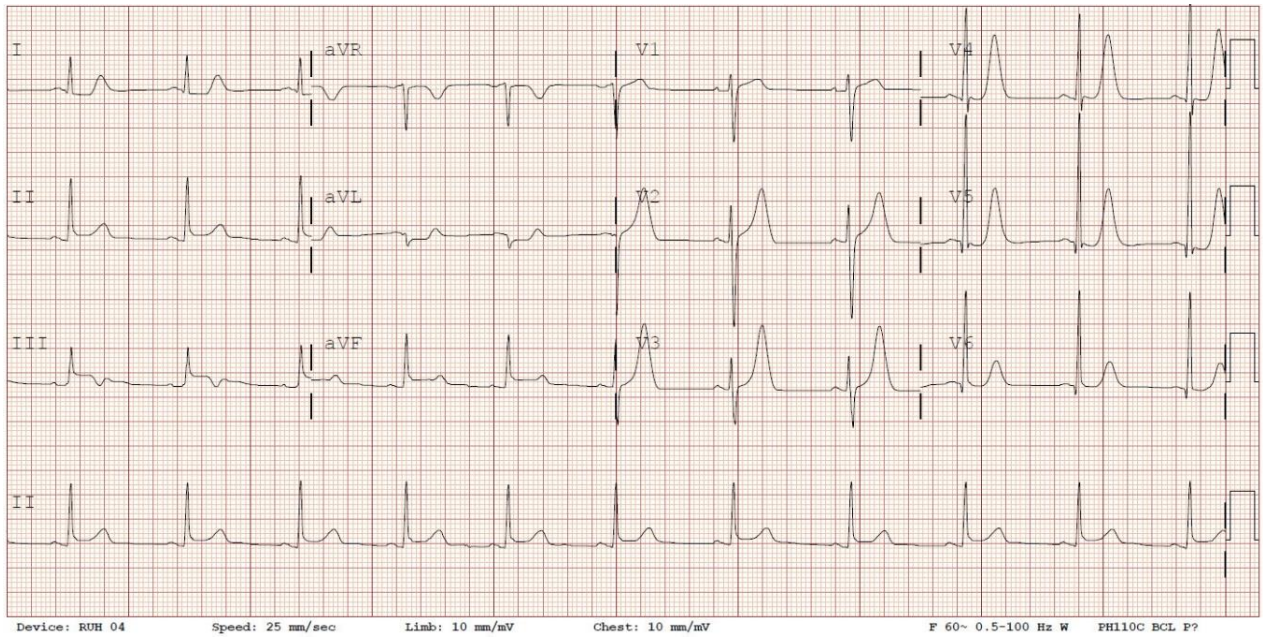

B



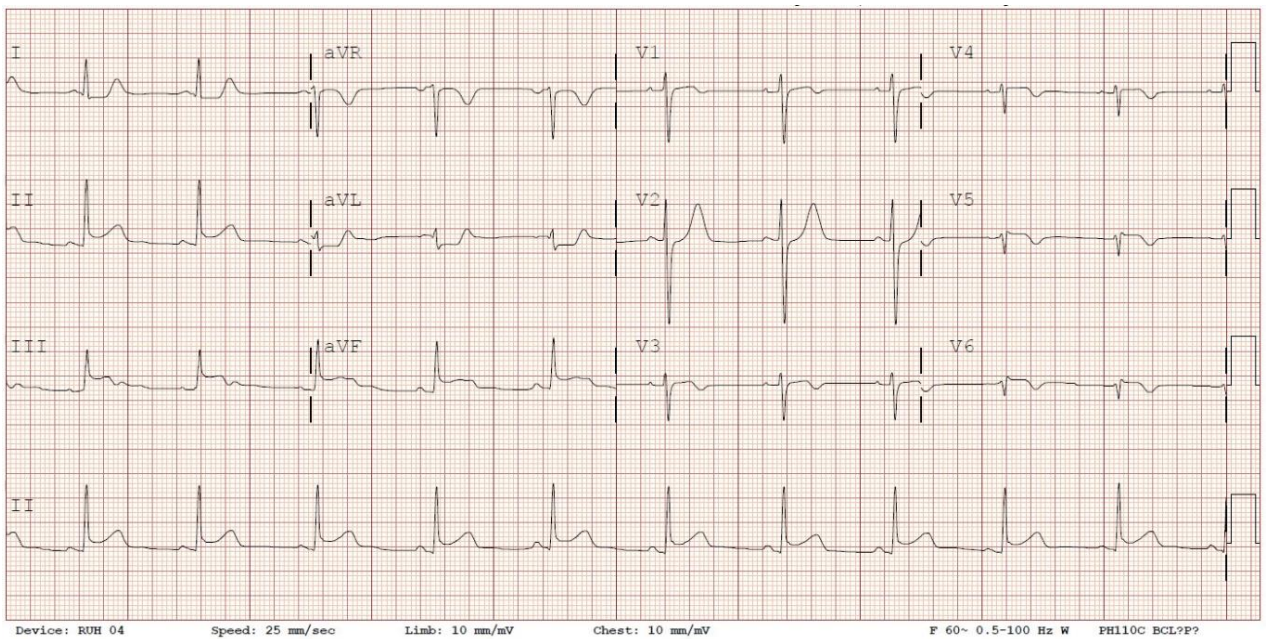

Supplemental Figure S1. (A) Initial electrocardiogram (ECG). This shows normal sinus rhythm with ST elevation in the inferior leads. There is reciprocal ST depression in the high lateral leads. **(B)** This ECG shows ST elevation in the right sided leads (V3-6).